



圖1

▲ 眼眶周圍、喙部外部有多量大小不一的疣狀突起病灶



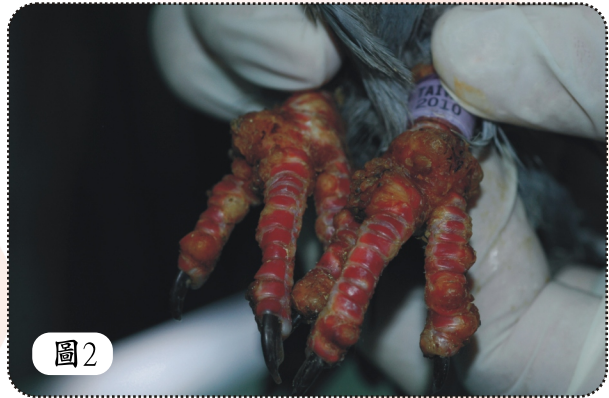

圖2

▲ 腳爪有疣狀突起病灶，呈潮紅



圖3

▲ 體表可見大小約 $506 \times 566 \mu\text{m}$ 的羽虱

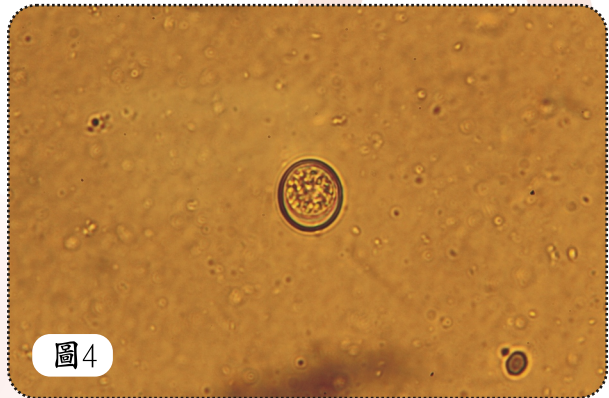

圖4

▲ 糞檢可見大小約 $16.5 \mu\text{m}$ 的球蟲卵

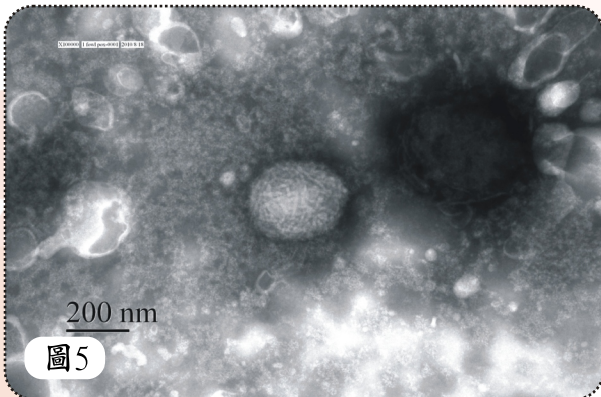

圖5

▲ 直徑約 290 nm ，長約 333 nm 之痘病毒

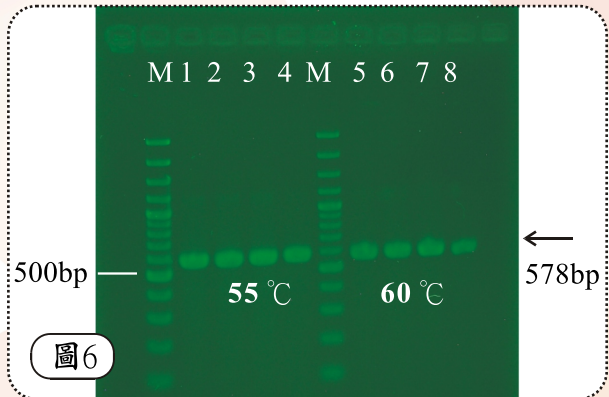

圖6

▲ PCR產物電泳圖 (M: 100bp maker; Lane 4、8: 陽性對照; Lane 1-3: 操作於 55°C annealing之痂皮樣本; Lane 5-7: 操作於 60°C annealing之痂皮樣本)

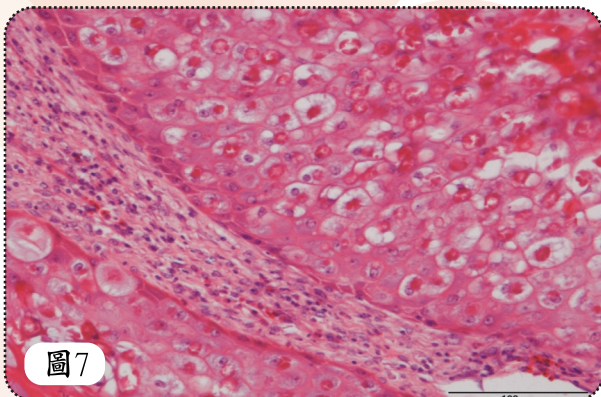

圖7

▲ 皮膚鱗狀上皮細胞的細胞質內可見嗜酸性病毒包涵體 (H&E stain, 200x)

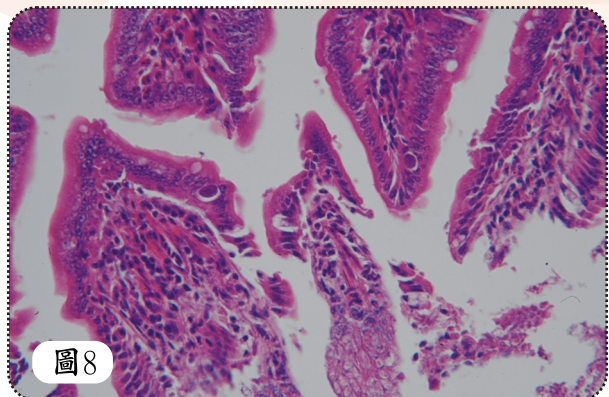

圖8

▲ 小腸上皮細胞內可見約 $0.2 \times 0.3 \mu\text{m}$ 之球蟲卵囊 (H&E stain, 400x)